The role of different genes in causing infection of ectodermal dysplasia patients: A systematic review

Saeed Dorgaleleh¹, Zahra Toutounchi², Mahsa Soltani², Karim Naghipoor¹, Morteza Oladnabi^{3, 4, 5*}

¹Student Research Committee, Golestan University of Medical Sciences, Gorgan, Iran; ²Department of Microbiology, Faculty of Biological Sciences, Alzahra University, Tehran, Iran; ³Ischemic Disorders Research Center, Golestan University of Medical Sciences, Gorgan, Iran; ⁴Stem Cell Research Center, Golestan University of Medical Sciences, Gorgan, Iran; ⁵Gorgan Congenital Malformations Research Center, Golestan University of Medical Sciences, Gorgan, Iran; Iran

*Corresponding author: Morteza Oladnabi, Department of Medical Genetics, School of Advanced Technologies in Medicine, Golestan University of Medical Sciences, Gorgan, Iran. E-mail: oladnabidozin@yahoo.com DOI: 10.22034/HBB.2022.05

Received: November 28, 2021; Accepted: February 28, 2022

ABSTRACT

Ectodermal dysplasia (ED) is a genetic disorder which is characterized by deficient tissues from ectoderm and mesoderm. In this systematic review, two researchers searched keywords such as Ectodermal Dysplasia and Hypohidrotic Ectodermal Dysplasia (HED) in Medline (PubMed), Scopus, and Web of Science databases were searched until June 2020. In the first search 885 articles were found. After including and excluding criteria, included articles were reduced to 53 in Scopus, 11 in Web of Science, and 11 in PubMed. The point is that out of 75 selected studies, 52 articles were identified the cause of infection in ectodermal dysplasia as mutations in the NEMO gene and its subsets.

Keywords: Ectodermal dysplasia, infection, immunodeficiency, NEMO, NF-KB

INTRODUCTION

Ectodermal Dysplasia (ED) is a heterogeneous group of disorders characterized by a deficiency of tissues that originate from ectoderm and mesoderm. Therefore, sparse hair, pegshaped teeth, and abnormal nails are typical in this congenital disorder. In this disorder, individuals are susceptible to

severe infections. This rare disease happens in every 100/000 live births. More than 160 specific syndromes with different inheritance patterns are associated with this syndrome [1,2]. Two common forms of ED are: hidrotic and anhidrotic or hypohidrotic. Hypohidrotic Ectodermal Dysplasia (HED) is determined with a defect in hair growth, teeth, and sweat glands. Also, it shows a decrease in the production of mucus in the respiratory system. The difference between anhidrotic and hypohidrotic ectodermal dysplasia is the type of inheritance pattern and the reduction or absence of sweat glands [3]. HED can be inherited as X-linked recessive, autosomal dominant. and autosomal recessive that abnormal cell signaling cascade creates growth, which is essential for appropriate forming ectodermal-derived tissues function. Xlink HED (the common form of HED; XLHED) caused by a mutation in the EDA gene mutation in EDAR and EDARADD genes causes autosomal recessive and dominant Many respiratory types. infections were reported in patients with autosomal recessive mutation in an EDARADD gene [4]. Ectodermal dysplasia with immunodeficiency (Xis linked recessive) a kind of immunological disorder caused by

Infection of ectodermal dysplasia mutations in the coding genes of nuclear factor Kappa-B (NEMO). NF-KB is an essential transcription regulator factor of ectodermal growth and adaptive immune function [5].

Activation NF-KB is a critical signaling event in immune responses downstream of different immune receptors such as Tolllike, interleukin-1, T cell, and B cell receptors. Classic or regular NF-KB activation depends path on the phosphorylation of two serine residues (ser32 and ser36) of IKBa, mediated by IKKB. There is a mutation in many components involves NF-KB activation, causes an immunodeficiency. which Moreover, infection demonstrations as a combined immunodeficient, almost there are in all patients show EDA [6]. Mutation in one regulator subunit of NF-kB route is known as NEMO (NF kappa B) IKK gamma critical modifier that makes two different forms of X-linked recessive ectodermal dysplasia: Incontinentia Pigmenti (IP) which is fatal in men HED and immunodeficiency (HED-ID) in which, dysfunction of NEMO causes a disturbance in the immune response to bacterial and viral infection in addition to HED [7]. People suffering from XLHED are at risk of severe pneumonia and respiratory infections at young ages.

Respiratory infections, wheezing, and frequent sinus infection can be continued in adults [5]. Immunodeficiency caused sensitivity to enclosed progenies bacteria, such as Streptococcus pneumonia, Haemophilus influenza, Mycobacteria, and infections. Herpes virus Repeated infections of the lower respiratory tract, which arising from enclosed bacteria, may cause permanent injury in body organs in patients with common variable immune deficiency (CVID). The bacterial disease can be partly due to the impact of NEMO mutation in the TIR signaling path [6]. Individuals with exon four deletion in EDARADD show frequent gene respiratory infections from childhood. Sometimes these chronic respiratory infections are seen in patients with Xlinked recessive and in people who have p.Trp135 -Val136del EDARADD gene mutations. In Children with EDA ID, usually, lungs (pneumonia), ears (Otitis Media), sinuses (Sinusitis), Lymph nodes (lymphadenitis), skin, bones, and digestive system get infected. This study aimed to determine the role of genes causing infection in patients with ectodermal dysplasia [8].

Infection of ectodermal dysplasia Search strategy

Preferred Reporting Items for Systematic Review and Meta-Analysis (PRISMA) checklist was used as a template for this review. In this systematic review, English such Medline databases as (via PubMed), Scopus, and Web of Science studies were published in English until June 24, 2020, were searched. Search keywords were a combination of (Ectodermal dysplasia ED or and hypohidrotic ectodermal dysplasia OR HED) and (Infection or Infestation and Infections or Infestations). First, two separate researchers reviewed the titles and the abstracts of articles. Those studies that seemed to be related were extracted and reviewed in their full text. In the second stage, the full text of the remaining articles was carefully reviewed, and articles that met the inclusion and exclusion criteria were systematically reviewed for the quality assessment (Figure 1).

Study selection

To avoid bias, two researchers performed the search independently. Database search was done for possible studies. Abstracts of the studies were screened to identify eligible studies, full-text articles were

obtained, assessed, and finally listed of included studies was made. This process was done independently by two reviewers, and the 3rd reviewer resolved any disagreement.

Data extraction

Finally, for extracting data from these articles' text, reviewers collected the data independently, collected data were combined, and compared for accuracy, the third reviewer resolved any discrepancies. Data collected from the selected studies included: articles in which both keywords ectodermal dysplasia and infection can be seen, and there were more than one or two simple sentences about them. Also, we picked articles related to ectodermal dysplasia by NEMO and NF-KB mutation and there was a relationship between this immunodeficiency and infection.

Results of studies in this search strategy, 885 English language articles were identified. After applying the following restrictions, 75 articles were included in the study: years: 2014–2020, language: English, document type (Review), nonassociation of infection with ectodermal dysplasia, mention the ectodermal dysplasia only in reference, not in the text, partial reference to infection in one sentence, articles that are related to Infection of ectodermal dysplasia ectodermal dysplasia but do not mention infection, Infection is associated with other diseases and genetic defects, Articles about Aplasia cutis congenital, duplication of articles and articles related to ED syndromes and diseases such as aplasia cutis, EB, etc., were removed. During the search, 75 articles were selected according to including and excluding criteria.

Nuclear factor KB (NF-KB)

Of the total number of articles included, 52 were related to mutations in these developmental gene. X-link patients' recessive is a significant modulator (NEMO) with a defective immune system and mutation-induced growth in the nuclear factor KB (NF- KB) gene. NF KB is a primary transcriptional regulator of ectodermal growth and adaptive immune function. Hypomorphic mutations in NF KB (NEMO) encoded by the IKBKG / NEMO gene on the X chromosome lead to immunodeficiency HED. Immune deficiency leads to susceptibility to encapsulated pathogenic bacteria, such as Streptococcus pneumonia and Haemophilus influenza, mycobacteria, and herpes viruses. Recurrent lower respiratory tract infections caused by bacteria may cause permanent organ damage in patients with variable immunodeficiency. Common

Immunodeficiency Variable (CVID). Fungal infections have been described in 10 % of patients with HED ID. They also suffer from Streptococcus pneumonia, urinary meningitis, recurrent tract infections, and recurrent upper and lower airway infections [6]. In one study, patients with HED-ID due to IKK-gamma NEMO mutation were also examined. They finally concluded that the BK virus could infect cortical nerve cells in humans and cause debilitating encephalopathy with minimal demyelination. Human BK polyomavirus (BKV) is activated under conditions of immune suppression that lead to nephropathy or inflammation of the bladder [8]. The IKBKB mutation (c. 1292dupG) in infants is characterized by the early onset of bacterial, viral, fungal, and mycobacterial infections. Genes in the IKK / NF κ B pathway, such as NEMO and ΙκBa, act in both hematopoietic and nonhematopoietic cells, leading to additional immune findings both disorders, such as

Infection of ectodermal dysplasia

ectodermal dysplasia and colitis. Reported infections include *Klebsiella*, *Pseudomonas*, *Haemophilus influenzae*, *Staphylococcus aureus*, Mycobacteria, and several viral infections (rotavirus, norovirus, parainfluenza, RSV, CMV) [9].

Furthermore, they commonly are encountered with infections caused by pyogenic bacteria (87 %), Mycobacteria (44 %), viruses (21 %), and fungal and opportunistic pathogens (10 %) [10]. Pseudomonas aeruginosa infection occurs in patients with EDA ID with IKBKG. They suffered from several debilitating infections, including gram-positive and gram-negative bacteria and Non-Tuberculous Mycobacterium (NTM), and one of the Patients with Pneumocystis *jirovecii pneumonia* [11] (Figure 2).

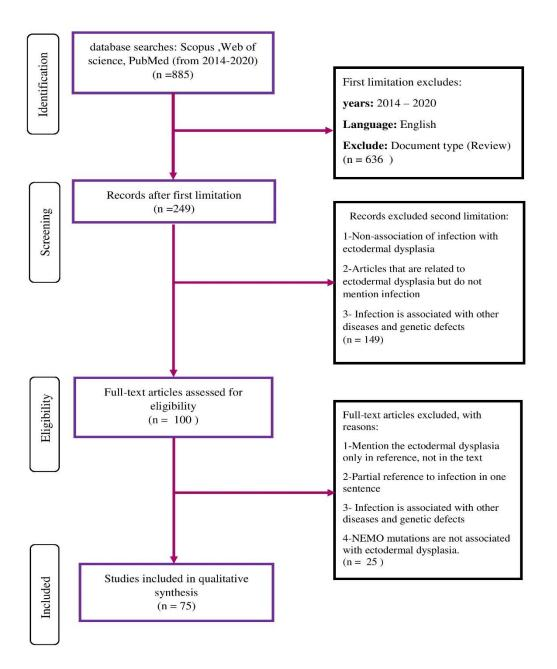

Figure 1. Flowchart of the systematic review based on the PRISMA checklist.

PKP1

Three articles described from the number of articles included Ectodermal Dysplasia-Skin Fragility Syndrome (ED SFS) is a rare genodermatosis caused by a mutation in the PKP1 gene that encodes plakophilin-1 protein. Mutations cause chest infections, pneumonia, skin infections, and other common infections [12,13].

EDARADD

Four articles described in connection with multiple lung infections. Patients who have exon four deletions in EDARADD show recurrent respiratory infections. Patients with X-linked HED, autosomal recessive and mutated EDARADDs had recurrent rhinitis and multiple respiratory infections. EDARADD interacts with the TAB2 RATRAF6 /TAK1 set required by EDAR to activate NFKB [7,14].

EDA

Of the included articles, four were related to mutations in the EDA (most common ectodermal dysplasia) gene. That is, X-linked hypohidrotic ectodermal dysplasia (XLHED) in humans leads to lung infections. Upper respiratory tract infections and infections of the eyes and airways are pneumonia, wheezing, respiratory infections, recurrent sinus infections, and group B streptococci (*Streptococcus agalactiae*) [5, 15–17].

TP63

Three Articles on Acro-Dermato-Ungual-Lacrimal-Tooth syndrome (ADULT) are part of a heterogeneous group of Ectodermal Dysplasia (ED) caused by TP63 mutations, indicating autosomal Chronic dominant inheritance. ear infections have been common in all patients with Streptococcus pyogenes and Staphylococcus haemolyticus. In patients with AEC syndrome due to a mutation in TP63, which encodes the p63 protein, it is essential to preserve epidermal stem cells reported by S. aureus and other grampositive and gram-negative bacteria [18-20].

Other genes

A mutation in the BRAF gene and GJB2 and cause infections such as nail and skin infections [21,22]. Mutations in genes that encode components of the intraflagellar transport complex A (IFT-A) lead to Sensenbrenner syndrome, which is cranioectodermal dysplasia, and

respiratory infections caused by viruses such as adenovirus and rhinovirus is seen [23]. Heterozygous mutations in IFT122, one of the IFT-A genes, also cause this syndrome, and hepatitis can be seen in these patients [24]. Biallelic mutations in WDR19 and TEKT1, which express tektin-1, lead to ciliary dyskinesia, and mutations in WDR19 are associated with cranioectodermal dysplasia. This airway ciliary dyskinesia is associated with severe respiratory infections. Treatment is with siTEKT1 [25]. Mutations in WDR35 also lead to cranioectodermal dysplasia (Sensenbrenner syndrome), a respiratory infection associated with Pseudomonas aeruginosa tracheitis [26].

Various types of epidermal disorders, along with approximately GJB2 mutations, include: Keratitis-ichthyosisdeafness (KID), defeating ectodermal syndrome (KID) is a rare debilitating ectodermal dysplasia. Infection is susceptible. Fungal infections increase susceptibility to skin infections. Common nail infections, cutaneous mycoses and common bacterial skin infections [21]. They studied salivary gland disorders and their effects on oral microbiota. HED is the most common form caused by a mutation in the EDA gene located on the X chromosome's extended arm. HED is

HBB. 5(4): 86-104

Infection of ectodermal dysplasia

caused by a mutation in the GJB6 gene, located on chromosome 13 (locus 13q12), encoding. In these patients, hypoplastic maxillary glands and abnormal growth of partial salivary glands have also been described. In this study, the number of the mutants streptococci and yeast was high. On the other hand, the number of lactobacilli was low. In the case of immunodeficiency disorder in the ED, we assume that patient two is diagnosed with Candida albicans angular cheilitis after confirmation of the diagnosis. Respiratory infections were also reported [27]. In an article, anhidrotic ectodermal dysplasia with immunodeficiency (AED ID) is a rare syndrome characterized by changes in the differentiation of ectoderm-derived structures such as teeth, hair, and sweat glands, and impaired immune function. Children with this defect and the X link develop a respiratory infection encapsulated with pyogenic bacteria, mycobacteria, viruses, and fungi. Patients with AD mutation in IKBA suffer from severe pyogenic bacterial infections, including pneumonia, due to β hemolytic type A streptococcus, Staphylococcus aureus, Pseudomonas aeruginosa, Klebsiella pneumonia, and Serratia marcescens [28]. In an article, Subungual Squamous Cell Carcinoma

(SSCC) is a rare malignancy reported on the toe. Moreover, lesions can be treated topically; distal phalanx amputation is usually the recommended treatment option/radiation therapy [29]. An article Mutation in ORAI1 leads to the ablation of CRAC (Calcium-Release Activated Calcium) channel, characterized by SCID, autoimmunity, hypotension, and ectodermal dysplasia, and enamel defects and causes herpes virus infections including CMV, Pneumonia becomes P.jirovecii [30]. In an article, diseases such as Chronic Granulomatous isease (CGD) also infect, which is a skin manifestation of ectodermal dysplasia [31].

According to the PRISMA checklist in the first search in three databases, 885 articles were found from consideration search strategy. After including and excluding criteria, included articles was reduced to 53 in Scopus, 11 in Web of Science, and 11 in PubMed. The noteworthy point is that out of 75 selected studies, 52 articles identified the cause of infection in patients with ectodermal dysplasia as mutations in the NEMO gene and its subsets. Ectodermal dysplasia (ED) is a set of disorders in which the ectoderm or ectoderm-derived structures are involved in mutations in various

Infection of ectodermal dysplasia

genes. Most affected areas: skin, sweat glands, hair, nails. Moreover, it is the teeth that grow abnormally. Each person with ectodermal dysplasia may have a different phenotype. It depends on which part is involved. For example, in one patient, hair and nails may be involved, while in another, the sweat glands and affected. teeth may be In this heterogeneous disorder, mutations in some genes cause cystic immunodeficiency and infection [3]. Mutations in genes involved in the production of sweat glands cause the patient to lack or reduce sweating, leading to bacterial, viral. fungal infections and a weakened immune system. ED cannot be cured, but the symptoms can be treated or controlled. If not taken promptly, it can be lifethreatening. Nikita Raje et al. Showed that mutations in NEMO and its subtypes cause ectodermal dysplasia, which is characterized by hypohidrosis, hair breakage, conical teeth, and premature tooth loss [79]. Kappa B (NEMO) is susceptible to bacterial infections such as Streptococcus pneumonia, Staphylococcus aureus, Pseudomonas aeruginosa, Haemophilus influenzae, Mycobacterium and less viral and fungal infections [6]. They also showed that a

defect in the NEMO gene increased IgM levels in 15 % of patients. They further found that mutations in one of the NEMO subsets called the NF-kappa B alpha Deficiency Inhibitor (IKBA in patients with) are susceptible to infection with *Pneumocystis jirovecii, mucosal candidiasis, Listeria monocytogenes, Serratia marcescens,* Escherichia

Infection of ectodermal dysplasia

Generally, candidiasis is a cutaneous mucosa and parainfluenza [51]. In a study, Elena Daniel *et al.* included 12 patients suspected of having ectodermal dysplasia and its subgroups. After studies, they found that mutations in different genes cause-specific organs' involvement that causes different infections [80].

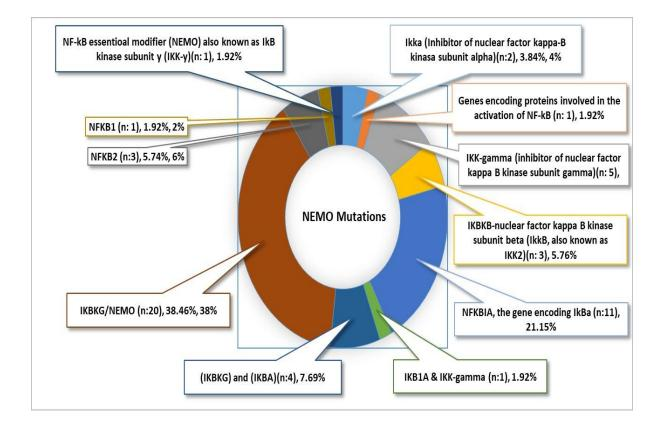

Figure 2. Types of Nuclear factor-KB (NF-KB) Mutations.

CONCLUSION

The results showed that mutations in various genes cause infection in ectodermal dysplasia patients, but the leading and most common cause of infection, which also causes a defect in the immune system, can be considered mutations the NEMO gene.

REFERENCES

[1]. Dorgaleleh S, Naghipoor K, OladnabiM. Telomere shortening occurs in patientswith ectodermal dysplasia. *Health*

Biotechnology and Biopharma. 2020; 4(4): 1-5.

[2]. Dorgaleleh S, Naghipoor K,
Hajimohammadi Z, Oladnabi M.
Molecular basis of ectodermal dysplasia: a comprehensive review of the literature. *Egypt J Dermatol Venerol.* 2021; 41: 55-66.

[3]. Siegel MB, Potsic WP. Ectodermal dysplasia: the otolaryngologic manifestations and management. *Int J pediatr otorhinolaryngol*. 1990; 19(3): 265-71.

[4]. Chaudhary AK, Girisha KM, Bashyam MD. A novel EDARADD5'splice site mutation resulting in activation of two alternate cryptic 5'-splice sites causes autosomal recessive Hypohidrotic Ectodermal Dysplasia. *Am J Med Genet A*. 2016; 170(6): 1639-41.

[5]. Li S, Zhou J, Zhang L, et al. Ectodysplasin A regulates epithelial barrier function through sonic hedgehog signalling pathway. *J Cell Mol Med*. 2018; 22(1): 230-40.

[6]. Giardino G, Cirillo E, Gallo V, *et al.*B cells from nuclear factor KB essential modulator deficient patients fail to differentiate to antibody secreting cells in

Infection of ectodermal dysplasia response to TLR9 ligand. *Clin Immunol.* 2015; 161(2): 131-35.

[7]. Cluzeau C, Marrakchi S, Picard C, Munnich A, Smahi A, Turki H. First homozygous large deletion in EDARADD gene associated with a severe form of anhidrotic ectodermal dysplasia. *J Eur Acad Dermatol.* 2019; 33(2): 55-57.

[8]. Darbinyan A, Major EO, Morgello S, *et al.* BK virus encephalopathy and sclerosing vasculopathy in a patient with hypohidrotic ectodermal dysplasia and immunodeficiency. *Acta Neuropathol Commun.* 2016; 4(1): 73.

[9]. Cuvelier GD, Rubin TS, Junker A, *et al.* Clinical presentation, immunologic features, and hematopoietic stem cell transplant outcomes for IKBKB immune deficiency. *Clin Immunol.* 2019; 205: 138-47.

[10]. Haverkamp MH, Marciano BE, Frucht DM, Jain A, van de Vosse E, Holland SM. Correlating interleukin-12 stimulated interferon- γ production and the absence of ectodermal dysplasia and anhidrosis (EDA) in patients with mutations in NF- κ B essential modulator (NEMO). *J Clin Immunol*. 2014; 34(4): 436-43.

[11]. McDonald DR, Geha RS. Human Immunodeficiencies Resulting From

Defective NF-κB Activation. *Stiehm's Immune Deficiencies*. Elsevier; 2014: 665-86.

[12]. Doolan BJ, Gomaa NS, Fawzy MM, *et al.* Ectodermal dysplasia-skin fragility syndrome: two new cases and review of this desmosomal genodermatosis. *Exp Dermatol.* 2020; 29(6): 520-530.

[13]. Abdalla EM, Has C. A plakophilin-1
gene mutation in an Egyptian family with
ectodermal dysplasia-skin fragility
syndrome. *Mol Syndromol.* 2014;
5(6):304-306.

[14]. May AJ, Headon D, Rice DP, Noble A, Tucker AS. FGF and EDA pathways control initiation and branching of distinct subsets of developing nasal glands. *Dev Biol.* 2016; 419(2): 348-56.

[15]. Wohlfart S, Meiller R, Hammersen J, et al. Natural history of X-linked hypohidrotic ectodermal dysplasia: a 5year follow-up study. Orphanet J Rare Dis. 2020; 15(1): 1-11.

[16]. Ogden E, Schandl C, Tormos LM.
Death due to complications of anhidrotic ectodermal dysplasia. *J Forensic Sci.* 2014; 59(6): 1672-74.

[17]. Kowalczyk-Quintas C, Schneider P. Ectodysplasin A (EDA)–EDA receptor *Infection of ectodermal dysplasia* signalling and its pharmacological modulation. *Cytokine Growth Factor Revs.* 2014; 25(2): 195-203.

[18]. Wenger T, Li D, Harr MH, *et al.* Expanding the phenotypic spectrum of TP63-related disorders including the first set of monozygotic twins. *Am J Med Genet A.* 2018; 176(1): 75-81.

[19]. Niculescu L, Wagner M, Westphal DS, *et al.* A Case of Ankyloblepharonectodermal Defects-cleft Lip/Palatesyndrome with Choanal Atresia and Skin Erosions: Phenotypic Variability of TP63related Disorders. *Acta Derm Venereol*. 2019; 99(1-2): 111-12.

[20]. Lapenna R, Ori M, Dehgani PM, Ricci G. Giant Temporal Lobe Abscess in a Patient With Ectodermal Dysplasia. *Otol Neurotol.* 2018; 39(6): 443-47.

[21]. Ramzan K, Huma R, Al-Numair NS, Imtiaz F, Al-Sayed M. Evidence for an autosomal recessive pattern of inheritance in Keratitis-ichthyosis-deafness (KID) syndrome: Exome sequencing reveals a novel homozygous GJB2 mutation. *Meta Gene*. 2019; 19: 15-22.

[22]. Wakusawa K, Kobayashi S, Abe Y, et al. A girl with cardio-facio-cutaneous syndrome complicated with status

epilepticus and acute encephalopathy. *Brain Dev.* 2014; 36(1): 61-63.

[23]. Bayat A, Kerr B, Douzgou S. The evolving craniofacial phenotype of a patient with Sensenbrenner syndrome caused by IFT140 compound heterozygous mutations. *Clin Dysmorphol*. 2017; 26(4): 247-51.

[24]. Moosa S, Obregon MG, Altmüller J, *et al.* Novel IFT122 mutations in three Argentinian patients with cranioectodermal dysplasia: expanding the mutational spectrum. *Am J Med Genet A.* 2016; 170(5): 1295-1301.

[25]. Ryan R, Failler M, Reilly ML, *et al.* Functional characterization of tektin-1 in motile cilia and evidence for TEKT1 as a new candidate gene for motile ciliopathies. *Hum Mol Genet.* 2018; 27(2): 266-82.

[26]. Li Y, Garrod AS, Madan-Khetarpal S, *et al.* Respiratory motile cilia dysfunction in a patient with cranioectodermal dysplasia. *Am J Med Genet A.* 2015; 167(9): 2188-96.

[27]. Gomes MF, Sichi LGB, Giannasi LC, et al. Phenotypic features and salivary parameters in patients with ectodermal dysplasia: Report of three cases. *Case Rep Dent.* 2018: 2409212.

Infection of ectodermal dysplasia

[28]. Roxo-Junior P, Mina I, Martins CSF.
Pulmonary Manifestations of Defects in
Innate Immunity. Pulmonary
Manifestations of Primary
Immunodeficiency Diseases. Springer;
2019: 169-92.

[29]. Grigorov Y, Philipov S, Patterson J, et al. Subungual squamous cell carcinoma associated with long standing onychomycosis: aggressive surgical approach with a favourable outcome. *Open Access Maced J Med Sci.* 2017; 5(4): 480.

[30]. Mendez-Echevarria A, González-Granado LI, Allende LM, et al. Fatal Pneumocystis jirovecii and Cytomegalovirus Infections in an Infant with Normal Trecs Count: Pitfalls of Newborn Screening for Severe Combined Immunodeficiency. *Pediatr infect dis j.* 2019; 38(2):157-60.

[31]. López-Hernández I, Guzmán-Martínez M, Medina-Vera I, et al. Clinical Manifestations in Carriers of X-Linked Chronic Granulomatous Disease in Mexico. *J Investig Allergol Clin Immunol*. 2019; 29(2): 134.

[32]. Büyükçelik M, Keskin M, Keskin Ö, et al. Autoimmune polyglandular syndrome type 3c with ectodermal

dysplasia, immune deficiency and hemolytic-uremic syndrome. *J Clin Res Pediatr Endocrinol*. 2014; 6(1): 47.

[33]. Casanova J-L. Severe infectious diseases of childhood as monogenic inborn errors of immunity. *Proc Natl Acad Sci.* 2015; 112(51): 7128-37.

[34.] Klemann C, Pannicke U, Morris-Rosendahl DJ, et al. Transplantation from a symptomatic carrier sister restores host defenses but does not prevent colitis in NEMO deficiency. *Clin Immunol.* 2016; 164: 52-56.

[35]. Burian M, Velic A, Matic K, et al. Quantitative proteomics of the human skin secretome reveal a reduction in immune defense mediators in ectodermal dysplasia patients. *J Invest Dermatol*. 2015; 135(3): 759-67.

[36]. Inoue Y, Shimizu A, Suto M, et al. Cutaneous squamous cell carcinoma, thyroid cancer and Langerhans cell histiocytosis in a patient with X-linked recessive Mendelian susceptibility to mycobacterial diseases with a nuclear factor- κ B essential modifier mutation. *J Dermatol.* 2018; 45(8): 1017-1019.

[37]. Mooster JL, Le Bras S, Massaad MJ, et al. Defective lymphoid organogenesis underlies the immune deficiency caused *Infection of ectodermal dysplasia* by a heterozygous S32I mutation in IκBα. *J Exp Med*. 2015;212(2): 185-202.

[38]. Ong RYL, Chan S-WB, Chew SJ, et al. Disseminated Bacillus-Calmette-Guérin infections and primary immunodeficiency disorders in Singapore: A single center 15year retrospective review. *Int J Infect Dis*. 2020; 97: 117-25.

[39]. Van Asbeck E, Ramalingam A, Dvorak C, Chen T-J, Morava E. Duplication at Xq28 involving IKBKG is associated with progressive macrocephaly, recurrent infections, ectodermal dysplasia, benign tumors, and neuropathy. *Clin Dysmorphol.* 2014; 23(3): 77-82.

[40.]. Seghezzo SP, Dvorak CC, Cowan MJ, Puck JM, Dorsey MJ. Extended Follow-up After Hematopoietic Cell Transplantation for IκBα Deficiency with Disseminated Mycobacterium avium Infection. *J Clin Immunol.* 2019: 1-3.

[41]. Miot C, Imai K, Imai C, et al.
Hematopoietic stem cell transplantation in
29 patients hemizygous for hypomorphic
IKBKG/NEMO mutations. *Blood*.
2017;130(12): 1456-67.

[42]. Ichimiya Y, Sonoda M, Ishimura M,Kanno S, Ohga S. HemorrhagicPneumonia as the First Manifestation ofAnhidrotic Ectodermal Dysplasia with

Immunodeficiency. *J Clin Immunol*. 2019;39(3): 264-66.

[43]. Carlberg VM, Lofgren SM, Mann JA, et al. Hypohidrotic ectodermal dysplasia, osteopetrosis, lymphedema, and immunodeficiency in an infant with multiple opportunistic infections. *Pediatr Dermatol.* 2014; 31(6): 716-21.

[44]. Hsu AP, Zerbe CS, Foruraghi L, et al. IKBKG (NEMO) 5' untranslated splice mutations lead to severe, chronic disseminated mycobacterial infections. Clin Infect Dis. 2018; 67(3): 456-59.

[45]. Boisson-Dupuis S, Bustamante J, El-Baghdadi J, et al. Inherited and acquired immunodeficiencies underlying tuberculosis in childhood. *Immunol Rev*. 2015;264(1):103-120.

[46]. Khan TA, Schimke LF, Amaral EP, et al. Interferon-gamma reduces the proliferation of M. tuberculosis within macrophages from a patient with a novel hypomorphic NEMO mutation. *Pediatr Blood Cancer*. 2016; 63(10): 1863-1866.

[47]. Yu H-H, Hu T-C, Lee N-C, et al. Mycobacterium abscessus infection in a boy with X-linked anhidrotic ectodermal dysplasia, immunodeficiency. *J Microbiol Immunol Infect*. 2019; 52(3): 504-506

Infection of ectodermal dysplasia

[48]. Lionakis MS, Netea MG, Holland SM. Mendelian genetics of human susceptibility to fungal infection. *Cold Spring Harb Perspect Med*. 2014; 4(6): 19638.

[49]. Ramírez-Alejo N, Yamazaki-Nakashimada M, Santos-Argumedo L.
Mycobacterial Infection, Ectodermal Dysplasia and Thrombocytopenic Purpura. *Pediatric Immunology*. Springer; 2019: 777-80.

[50]. Martuszewski A, Paluszkiewicz P, Sierżęga-Staykov K, et al. Successful Allogeneic Stem Cell Transplantation in Nuclear Factor-Kappa B Essential Modulator Deficiency Syndrome After Treosulfan-Based Conditioning: A Case Report. *Transplant Proc.* 2020; 647-652.

[51]. Ricci S, Romano F, Nieddu F, Picard C, Azzari C. OL-EDA-ID syndrome: a novel hypomorphic NEMO mutation associated with a severe clinical presentation and transient HLH. *J Clin Immunol.* 2017; 37(1): 7-11.

[52]. Huppmann AR, Leiding JW, Hsu
AP, et al. Pathologic findings in NEMO
deficiency: a surgical and autopsy survey. *Pediatr Dev Pathol.* 2015; 18(5): 387-400.

[53]. Tuijnenburg P, Allen HL, de Bree GJ, et al. Pathogenic NFKB2 variant in the ankyrin repeat domain (R635X) causes a variable antibody deficiency. Clin Immunol. 2019; 203: 23-27.

[54]. Picard C, Gaspar HB, Al-Herz W, et al. International union of immunological societies: 2017 primary immunodeficiency diseases committee report on inborn errors of immunity. *J Clin Immunol*. 2018; 38(1): 96-128.

[55]. Kaustio M, Haapaniemi E, Göös H, et al. Damaging heterozygous mutations in NFKB1 lead to diverse immunologic phenotypes. J Allergy Clin Immunol. 2017; 140(3): 782-796.

[56]. Nielsen C, Jakobsen MA, Larsen MJ, et al. Immunodeficiency associated with a nonsense mutation of IKBKB. *J Clin Immunol*. 2014; 34(8): 916-921.

[57]. Ohnishi H, Kishimoto Y, Taguchi T, et al. Immunodeficiency in two female patients with incontinentia pigmenti with heterozygous NEMO mutation diagnosed by LPS unresponsiveness. *J Clin Immunol*. 2017; 37(6): 529-38.

[58]. Burns SO, Plagnol V, Gutierrez BM, et al. Immunodeficiency and disseminated mycobacterial infection associated with homozygous nonsense mutation of ΙΚΚβ. J Allergy Clin Immunol. 2014; 134(1): 215-18.

Infection of ectodermal dysplasia

[59]. Bucciol G, Moens L, Bosch B, et al. Lessons learned from the study of human inborn errors of innate immunity. *J Allergy Clin Immunol*. 2019;143(2): 507-27.

[60]. Sogkas G, Adriawan IR, Ringshausen FC, et al. A novel NFKBIA variant substituting serine 36 of I κ B α causes immunodeficiency with warts, bronchiectasis and juvenile rheumatoid arthritis in the absence of ectodermal dysplasia. *Clin Immunol.* 2020; 210: 108269.

[61]. Boisson B, Puel A, Picard C, Casanova J-L. Human $I\kappa B\alpha$ gain of function: a severe and syndromic immunodeficiency. *J Clin immunol*. 2017; 37(5): 397-412.

[62]. Braue J, Murugesan V, Holland S, et al. NF-κB essential modulator deficiency leading to disseminated cutaneous atypical mycobacteria. *Mediterr J Hematol Infect Dis.* 2015; 7(1): 2015010.

[63]. Arva NC, Schafernak KT. Rare presentations of Epstein-Barr virus– associated smooth muscle tumor in children. *Pediatr Dev Pathol.* 2016; 19(2): 132-38.

[64]. Karaca N, Aksu G, Ulusoy E, et al. Disseminated BCG infectious disease and hyperferritinemia in a patient with a novel NEMO mutation. *J Investig Allergol Clin Immunol.* 2016; 26(4): 268.

[65]. Hayashi S, Yokoi T, Hatano C, et al. Biallelic mutations of EGFR in a compound heterozygous state cause ectodermal dysplasia with severe skin defects and gastrointestinal dysfunction. *Hum Genome Var.* 2018; 5(1): 1-4.

[66]. Cadieux-Dion M, Safina NP, Engleman K, et al. Novel heterozygous pathogenic variants in CHUK in a patient with AEC-like phenotype, immune deficiencies and 1q21. 1 microdeletion syndrome: a case report. *BMC Med Genet*. 2018; 19(1): 41.

[67]. Morino K, Honma Y, Kumei S, *et al.* Recombinant thrombomodulin used to successfully treat cronkhite-Canada syndrome with disseminated intravascular coagulation due to sepsis in a compromised Patient: A Case Report. *Intern Med.* 2018: 633.

[68]. Pietrzak A, Grywalska E, Gerkowicz A, et al. Immune system disturbances in Clouston syndrome. *Int J Dermatol.* 2016; 55(5): 241-49.

[69]. Bot A. Molecular, genetic and cellular aspects related to primary and acquired immunodeficiencies. *Taylor & Francis*; 2016; 35(1).

Infection of ectodermal dysplasia

[70]. Ahiskalioglu EO, Ahiskalioglu A, Firinci B, Dostbil A, Aksoy M. Anesthetic management of a pediatric patient with hypohidrotic ectodermal dysplasia undergoing emergency surgery. *Rev Bras Anestesiol.* 2015; 65(6): 522-24.

[71]. de la Morena MT. Clinical phenotypes of hyper-IgM syndromes. *J Allergy Clin Immunol Pract.* 2016; 4(6): 1023-36.

[72]. Zhu F, Hu Y. Integrity of IKK/NF-KB Shields Thymic Stroma That
Suppresses Susceptibility to
Autoimmunity, Fungal Infection, and
Carcinogenesis. *BioEssays*.
2018;40(4):1700131.

[73]. Nagasawa M, Ohkawa T, Takagi M,
Imai K, Morio T. A stable mixed chimera after SCT with RIC in an infant with IKBα hypermorphic mutation. *J Clin Immunol*. 2017; 37(5): 413-14.

[74]. Shi C, Wang F, Tong A, et al. NFKB2 mutation in common variable immunodeficiency and isolated adrenocorticotropic hormone deficiency: a

case report and review of literature. *Medicine*. 2016; 95(40): 5081.

[75]. Hanisch BR, Saldana BJD, Keller
MD, Song X. High Rates of Community
and Hospital Acquired Infections in
Patients with Cellular
Immunodeficiencies. J Clin immunol.
2018; 38(7): 804-809.

[76]. Aird A, Lagos M, Vargas-Hernández A, *et al.* Novel heterozygous mutation in NFKB2 is associated with early onset CVID and a functional defect in NK cells complicated by disseminated CMV infection and severe nephrotic syndrome. *Front Pediatr.* 2019; 30(7): 303.

[77]. Maglione PJ, Simchoni N, Cunningham-Rundles C. Toll-like receptor signaling in primary immune deficiencies. *Ann Acad Sci.* 2015; 1356(1): 1-21.

Infection of ectodermal dysplasia

[78]. Gaschignard J, Levy C, Chrabieh M, *et al.* Invasive pneumococcal disease in children can reveal a primary immunodeficiency. *Clin Infect Dis.* 2014; 59(2): 244-51.

[79]. Raje N, Dinakar C. Overview of immunodeficiency disorders. *Immunol Allergy Clin.* 2015; 35(4): 599-623.

[80]. Daniel E, McCurdy EA, Shashi V, McGuirt Jr WF. Ectodermal dysplasia: otolaryngologic manifestations and management. *Laryngoscope*. 2002; 112(6): 962-67.